

Navigated transcranial magnetic stimulation in clinical practice and research

Jyrki P. Mäkelä^a

^a*BioMag Laboratory, HUS Medical Imaging Center, University of Helsinki and Helsinki*

University Hospital, P.O. Box 340, FI-00029 HUS, Finland

Correspondence: Jyrki Mäkelä, University of Helsinki and Helsinki University Hospital, P.O. Box 340, FI-00029 HUS, Finland. E-mail: jyrki.makela.@hus.fi, phone +358504279051, fax +358 9 47175781

Abstract. Navigated transcranial magnetic stimulation (nTMS) enables precise targeting of the induced electric field to selected cortical targets found by alignment of the head with a 3-D model of the subject's brain. This is particularly important in studies of patients as some diseases, such as brain tumors, may modify the brain anatomy and function so that the external skull landmarks are not any more aligned with the brain structures. Comparison with the preoperative nTMS and intraoperative direct electrical cortical stimulation (DECS) localization of hand muscle cortical representations has given distances of 3-12 mm between the two methods. Preoperative nTMS mapping is associated with smaller craniotomies and more extensive resections of tumors. Mapping of speech areas with nTMS during videoed object naming is less specific but more sensitive than DECS and produces reliable "negative" maps: if speech nTMS does not find an active area from the area to be resected, DECS findings are highly improbable as well. The first study of clinical impact infers that speech nTMS is associated with smaller craniotomies and less postoperative speech dysfunctions. Good understanding of the relation of nTMS activation sites with those obtained by DECS adds attractiveness of the use of nTMS also in the basic research of brain functions.

Keywords: nTMS, functional maps, preoperative planning, brain tumors, epilepsy surgery.

1. Introduction

Non-invasive transcranial magnetic stimulation (TMS) utilizes strong (about 1-2 T), rapidly changing (rise time about 100 μ s) magnetic fields to induce electrical currents in the cortex. Navigated TMS (nTMS) displays a dynamic estimate of the TMS-induced electric field on the individual 3-D magnetic resonance imaging (MRI) reconstruction of the subject's brain. The effects of TMS can be induced on any selected cortical target within the limits of the penetration of the magnetic field into the brain [Ruohonen and Karhu 2010].

Navigated TMS induces currents into the cortex. In neurosurgery, the need of functional mapping of the cortex to avoid injury of eloquent areas has led to use of direct electrical cortical stimulation (DECS) during or before the operation [(for references, see, e.g. Ojemann et al. 1989)]. The physiological changes induced by DECS are qualitatively similar to those induced by nTMS, whereas other preoperative non-invasive methods for functional cortical mapping (such as magnetoencephalography (MEG) or functional MRI (fMRI) rely on different physiological changes induced by sensory stimuli or motor activations (such as measurements of magnetic field in MEG or blood oxygenation changes in fMRI). Consequently, the preoperative non-invasive nTMS could be potentially well matched with the DECS, the current gold standard of neurosurgical functional localization. Indeed, non-invasive nTMS has been found to be useful in preoperative functional localization of motor cortex in patients having tumors close to the sensorimotor areas [Picht et al. 2009; 2012]. Protocols for preoperative localization of speech-related cortical areas by utilizing object naming and nTMS have also been developed [Lioumis et al., 2012]. This approach has been compared to DECS during awake

craniotomy [Picht et al., 2013; Tarapore et al. 2013]. and the results appear promising although not as systematic as those obtained in nTMS mapping of the motor cortex.

2. Material and Methods

2.1. nTMS-EMG

In BioMag laboratory, the motor representations of the limb muscles are mapped with a figure-of-eight coil assisted by online MRI-based navigation and dynamic induced electric field estimation (eXimia NBS software, Nexstim Ltd., Helsinki, Finland, the only device approved for preoperative functional cortical mapping by FDA; [Eldaief et al. 2014]). The motor “hotspot” is determined as a stimulation point eliciting largest peak-to-peak motor evoked potential (MEP) response from the selected muscle. The resting motor threshold (rMT), the smallest TMS intensity to reliably induce MEPs of the muscles, is determined in a standardized manner [Rossini et al. 1994]. The relevant cortical regions are then mapped with point to point stimulation using a slightly higher TMS intensity, (about 105-110% of rMT) to ensure the focality of the maps.

2.2. Video-nTMS

Sets of color pictures, normalized over visual and linguistic parameters, are displayed to the subjects who are asked to name them as quickly and precisely as possible. The experiment starts with baseline sessions without nTMS, followed by active nTMS sessions. Both are video-recorded for offline analysis. Unfamiliar or incorrectly named images in the baseline session are removed from the image set, and only fluently named images are used during nTMS. The pictures are displayed on a computer screen. The stimulation is done with 5-10 Hz, 1-2 s nTMS pulse trains delivered 300 ms after the picture onset. The stimulus intensity over different brain regions is calibrated by the strength of the electric field induced in the cortex. The coil is hand-held and moved freely between the pulse trains. Usually about 200-300 sites are stimulated within one hemisphere by moving the coil semi-randomly between the trains of pulses, following a grid-like pattern so that the tested target sites cover systematically a wide fronto-temporo-parietal cortical area (Figure 1). The baseline naming responses are compared with those recorded during nTMS. The types of nTMS-induced errors are classified, the corresponding nTMS locations are marked as speech-related, and are tagged by the observed error type. A commercial setup for the procedure (NexSpeech™, Nexstim Ltd., Helsinki Finland) is in use in more than 40 neurosurgical centers around the world.



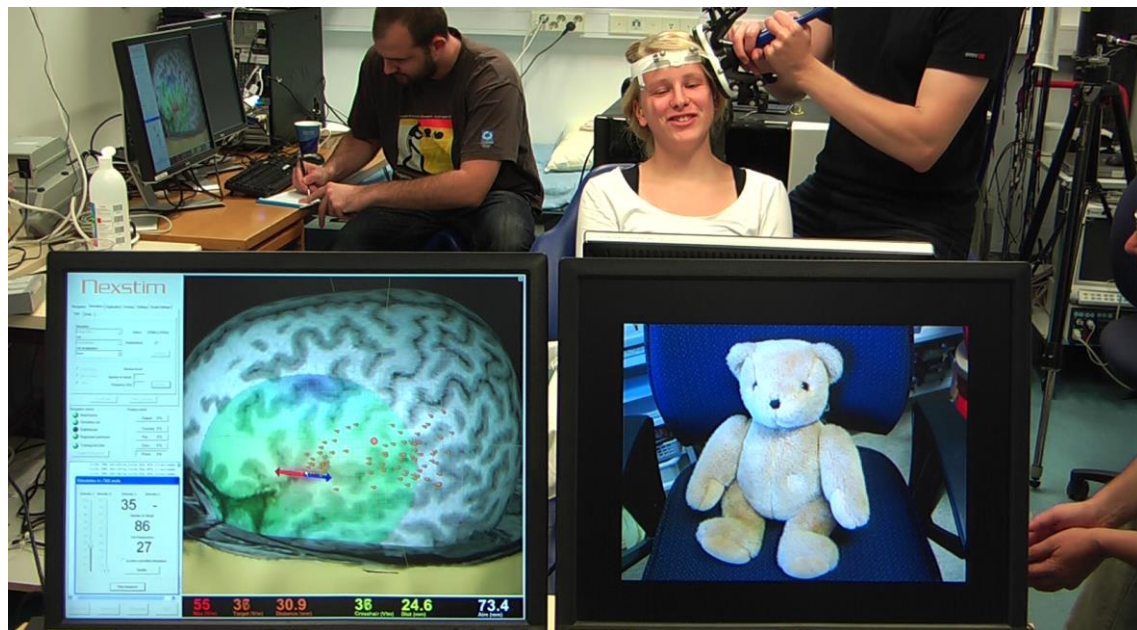

Figure 1. The prototype of a videoed nTMS speech experiment in BioMag laboratory. For details, see [Lioumis et al. 2012].

The resulting activation points and maps are transferred into the hospital picture archive and communication system (PACS) for data storage and flexible use from different hospital departments [Mäkelä et al. 2015]. The points can, for example, be transferred into the neuronavigation system of the neurosurgical operation room to add functionality to the anatomical visualization, or to be used as seeds for mapping the white matter tracts to be avoided during surgery (Figure 2; [Frey et al. 2012]).

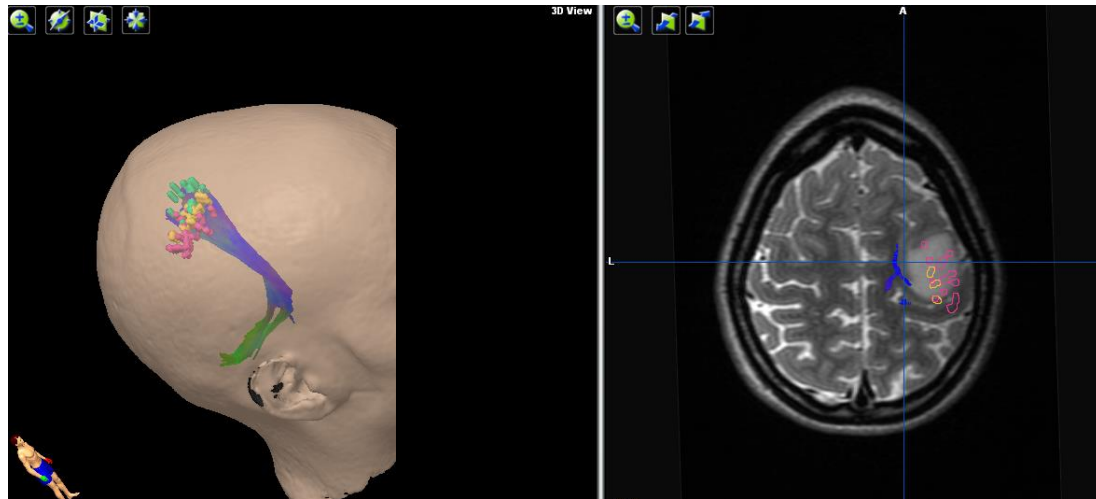

Figure 2: A figure capture from a neuronavigation station. Left: nTMS sites used as seeds to depict tractography. Right: nTMS sites for hand (red) and arm (orange) muscle activations drawn on the patient's MRI. Blue color indicates the tractography results. Courtesy of dr. Aki Laakso.

3. Results

In several series of brain tumor patients, comparison of the preoperative nTMS and intraoperative DECS localization of hand muscle cortical representations has given differences of 3-12 mm [Picht et al. 2009; 2011; Forster et al. 2011; Krieg et al. 2012]. nTMS provides useful information also in preoperative planning of epilepsy surgery [Vitikainen et al. 2009]; here the difference between hand muscle representations of nTMS and DECS has been reported to be about 12 mm [Vitikainen et al. 2013]. nTMS appears to be able to track also motor cortical representations strongly modified by disease processes [Mäkelä et al. 2013]. No adverse effects, such as seizures, have occurred in our mapping studies although the patients in epilepsy surgery planning are particularly prone to seizures. When compared with DECS, results of preoperative mapping with nTMS in tumor patients appear to compare favorably with mappings by functional MRI [Forster et al. 2011] and by MEG [Tarapore et al. 2012]. Use of nTMS motor mapping in planning radiosurgery has also been advocated [Picht et al. 2014].

The clinical usefulness of preoperative motor nTMS mapping has been probed. Frey et al. [2014] studied 250 consecutive patients with motor cortex nTMS, matched with pre-nTMS era control group ($n = 115$). Suspected involvement of primary motor cortex was disproved by nTMS mapping in 25% of cases. nTMS expanded surgical indication in 15%, and aided in planning of more extensive resection in 35% of the patients. The rate of gross total resections increased significantly from 42% to 59%. Progression-free-survival for low grade glioma was significantly better in the nTMS group at 22 months than in the control group at 15 months [Frey et al. 2014]. Another study described a prospectively enrolled cohort of 70 patients with supratentorial lesions in motor eloquent areas, mapped with nTMS in years 2010-2014, and a matched control group of 70 patients operated on without nTMS in 2007-2010. Patients in the nTMS group had significantly smaller craniotomies, and had significantly lower rate of residual tumor on postoperative MRI. The 9-month survival was significantly better in the nTMS than non-nTMS group [Krieg et al. 2015].

The mapping of speech-related cortical areas by nTMS has also been compared to DECS during awake craniotomy [Picht et al., 2013; Tarapore et al. 2013]. nTMS is sensitive but relatively non-specific in detecting the sites producing speech disturbance in DECS. False negative findings in

comparison with DECS are sparse and focus mainly on high parietal areas. Our experience indicates that mapping of speech-related cortex using the same parameters is approximately as accurate and safe also in patients undergoing planning for epilepsy surgery.

The first study probing clinical usefulness of preoperative speech nTMS has been published. Two groups of 25 patients were studied. Patients with an available rTMS speech mapping data had significantly smaller skull openings and less postoperative speech problems than those without the nTMS maps [Sollmann et al., 2015b]. The preoperative nTMS mappings of motor- and speech-related cortical areas are in routine clinical use in HUS.

4. Discussion

The preoperative functional mapping of the motor cortex by nTMS has proven to be useful and quite reliable, and has been adopted into a wide clinical use with a considerable speed. Preoperative mapping by nTMS can give important information to the neurosurgeons and has an impact on the surgery in more than half of the patients [Picht et al., 2012]. It may aid in objective preoperative risk-benefit balancing of the planned surgery, enable more targeted and smaller craniotomies, and faster and safer intraoperative DECS mappings. The first studies comparing the operational results of the patients with preoperative nTMS maps to historical controls without nTMS indicate a clear clinical benefit by preoperative nTMS motor cortex mapping [Frey et al. 2014; Krieg et al. 2015]. Double-blind studies are required to convincingly display this benefit. The mapping of speech-related cortical areas is still under development. Nevertheless, in addition to benefits described above for motor cortex mappings, preoperative speech mapping by nTMS has been suggested to be useful as speech-negative cortical areas need not to be tested by DECS, and to provide safer surgeries for patients that cannot undergo awake craniotomy [Picht et al., 2013]. The first results of clinical benefits in patients having preoperative speech mapping appear promising [Sollmann et al. 2015b]. Moreover, the speech nTMS results seem already to exceed those obtained by previously widely used fMRI speech mappings in brain tumor patients [Sollmann et al. 2013a; Ille et al. 2015].

Whereas the mapping of the motor cortex appears to be quite replicable across sessions [Forster et al. 2014] and successful in over 95% of the patients [Picht 2014], the efficacy of the nTMS to map the speech-related cortical areas varies considerably between individuals and experimental setups [Sollmann et al. 2013b]. The reported sensitivity and specificity values [Picht et al. 2013; Tarapore et al. 2013; Ille et al. 2015] are quite variable (between 15% - 98% for specificity) and suggest strong effects of slight variations in paradigms and interpretations of the results between the different laboratories using the methodology. Naming in some healthy subjects is quite resistant to nTMS. nTMS induces more errors in patients with speech disturbances than in those with fluent speech [Rösler et al. 2015]. Object naming is more sensitive to nTMS-induced disturbances than action naming [Hernandez-Pavon et al. 2014; Hauck et al. 2014]. Some anecdotal evidence suggests that the second language is more easily disrupted by nTMS than the mother tongue. The sites interfering with naming are not only limited to the left hemisphere, considered traditionally to be dominant in speech production; the functional significance of the right-hemisphere sites disturbing naming remains unclear [Rösler et al. 2015]. Thus, the methodology appears to provide ample opportunities for basic research as well. As the active sites display a considerable variability between subjects, adequate intra- and interindividual statistics are useful [Hernandez-Pavon et al. 2014].

The parameters of the nTMS speech mapping protocols are still not fully optimized for clinical use. False negative findings in parietal regions during nTMS speech disturbance are one of the unsolved issues. Use of action instead of object images probably does not diminish this problem [Hernandez-Pavon et al. 2014; Hauck et al. 2015], contrary to suggestions based on DECS [Lubrano et al. 2014]. The use of 0 ms lack between the picture and TMS train onset [Krieg et al. 2014] increases sensitivity in the parietal areas, but, unfortunately, may result in decreased specificity [Ille et al. 2015]. It has been convincingly demonstrated that small changes in stimulation site, coil orientation and its tilt with respect to the head surface influence the strength of induced MEPs [Schmidt et al. 2015]. At least similar sensitivity appears to affect the nTMS effects on picture naming [Sollmann et al. 2015b]. According to our experience, stimulation parameters may also need to be adjusted according to individual properties of the subjects. Probably a better understanding of the effects of nTMS on speech networks is required to iron out these issues. One possibility to advance the clinical usefulness of the results is to combine the nTMS mappings with MRI tractography, as suggested by a recent case report

[Sollmann et al. 2015c], preferably already during the stimulation sessions. Classification of various nTMS-elicited speech disturbances can probably be improved by recording associated modifications of vocalizations by sensitive accelerometers and automated analysis [Vitikainen et al. 2015].

5. Conclusions

Preoperative functional mapping of cortical regions by nTMS appears to be a useful, emerging approach for preoperative planning of neurosurgical operations. In addition, the precise match of the nTMS results with those obtained by DECS adds its attractiveness in non-invasive basic research of the brain functions.

Acknowledgements

The nTMS studies in BioMag laboratory have been supported by grants from SalWe Research program for Mind and Body (TEKES-the Finnish Funding Agency for Technology and Innovation grant 1104/10) and from the grants for project development by HUSLAB (MLE82TK005) and by HUS Medical Imaging Center (MLD81TK303 and MLD81TK304). Dr. Thomas Picht made valuable comments on the manuscript.

References

- Eldaief MC, Press DZ, Pascual-Leone A. Transcranial magnetic stimulation in neurology: A review of established and prospective applications. *Neurology: Clinical Practice*, 3: 519-526, 2013.
- Forster MT, Hattingen E, Senft C, Gasser T, Seifert V, Szelényi A. Navigated Transcranial Magnetic Stimulation and Functional Magnetic Resonance Imaging: Advanced Adjuncts in Preoperative Planning and Central Region Tumors. *Neurosurgery*, 68: 1317-1325, 2011.
- Forster MT, Limbart M, Seifert V, Senft C. Test-retest reliability of navigated transcranial magnetic stimulation of the motor cortex. *Neurosurgery* 10: 51-55, 2014.
- Frey D, Strack V, Wiener E, Jussen D, Vajkoczy P, Picht T. A new approach for corticospinal tract reconstruction based on navigated transcranial stimulation and standardized fractional anisotropy values. *Neuroimage*, 62 (3): 1600-1609, 2012.
- Frey D, Schilt S, Strack V, Zdunzyck A, Rösler J, Niraula B, Vajkoczy P, Picht T. Navigated transcranial magnetic stimulation improves the treatment outcome in patients with brain tumors in motor eloquent locations. *Neuro-Oncology* 16 (10): 1365 – 1372, 2014.
- Hauck T, Tanigawa N, Probst M, Wohlschlaeger A, Ille S, Sollmann N, Maurer S, Zimmer C, Meyer B, Ringel F, Krieg SM. Task type affects location of language-positive cortical regions by repetitive navigated transcranial magnetic stimulation mapping. *PLoS ONE*, 10(4): e0125298, 2015.
- Hernandez-Pavon JC, Mäkelä N, Lehtinen H, Lioumis P, Mäkelä JP. Effects of navigated TMS on object and action naming. *Frontiers in Neuroscience*, 8 : Article 660, pp. 1-9, 2014.
- Krieg SM, Shibani E, Buchmann N, Gempt J, Foerschler A, Meyer B, Ringel F (2012) Utility of Presurgical Navigated Transcranial Magnetic Brain Stimulation for the Resection of Tumors in Eloquent Motor Areas. *J Neurosurg*; 116: 994-1001.
- Krieg SM, Tarapore P, Picht T, Tanigawa N, Houde J, Sollmann N, Meyer B, Vajkoczy P, Berger MS, Ringel F, Nagarajan S. Optimal timing of pulse onset for language mapping with navigated repetitive transcranial magnetic stimulation. *Neuroimage*, 100: 219-236, 2014.
- Lioumis, P, Zhdanov, A, Mäkelä, N, Lehtinen, H, Wilenius, J, Neuvonen, T, Hannula, H, Deletis, V, Picht, T, Mäkelä, JP. A novel approach for documenting naming errors induced by navigated transcranial magnetic stimulation. *Journal of Neuroscience Methods*, 204: 349-354, 2012.
- Lubrano V, Filleron T, Démonet JF, Roux FE. Anatomical correlates for category-specific naming of objects and actions: A brain stimulation mapping study. *Human Brain Mapping*, 35: 429-432, 2014.
- Mäkelä, JP, Vitikainen, A-M, Lioumis, P, Paetau, R, Ahtola, E, Kuusela, L, Valanne, L, Blomstedt, G, Gaily, E. Functional plasticity of the motor cortical structures demonstrated by navigated TMS in two patients with epilepsy. *Brain Stimulation*, 6: 286-291, 2013.
- Mäkelä T, Vitikainen A-M, Laakso A, Mäkelä JP. Integrating nTMS data into a radiology picture archiving system. *Journal of Digital Imaging*, 28: 428-432, 2015.

- Ojemann G, Ojemann J, Lettich E, Berger M. Cortical language localization in left, dominant hemisphere. An electrical stimulation mapping investigation in 117 patients. *Journal of Neurosurgery*, 71: 316-326, 1989.
- Picht T, Mularski S, Kuehn B, Vajkoczy P, Kombos T, Suess O. (2009). Navigated transcranial magnetic stimulation for preoperative functional diagnostics in brain tumor surgery. *Neurosurgery* 65: 93–98.
- Picht T, Schmidt S, Brandt S, Frey D, Hannula H, Neuvonen T, Karhu J, Vajkoczy P, Suess O. Preoperative functional mapping for rolandic brain tumor surgery: comparison of navigated transcranial magnetic stimulation to direct cortical Stimulation. *Neurosurgery*, 69: 581-589, 2011.
- Picht T, Schulz J, Hanna M, Schmidt S, Suess O, Vajkoczy P. Assessment of the influence of navigated transcranial magnetic stimulation on surgical planning for tumors in or near the motor cortex. *Neurosurgery*, 70: 1248-1257, 2012.
- Picht T, Krieg SM, Sollmann N, Rösler J, Niraula B, Neuvonen T, Savolainen P, Mäkelä JP, Lioumis P, Deletis V, Meyer B, Vajkoczy P, Ringel F. A comparison of language mapping by presurgical navigated transcranial magnetic stimulation and direct cortical stimulation during awake surgery. *Neurosurgery*, 72:808–819, 2013.
- Picht T, Schilt S, Frey D, Vajkoczy P, Kufeld M. Integration of navigated brain stimulation data into radiosurgical planning: potential benefits and dangers. *Acta Neurochirurgica*, 156:1125–1133, 2014.
- Picht T. Current and potential utility of transcranial magnetic stimulation in the diagnostics before brain tumor surgery. *CNS Oncology* 3: 299-310, 2014.
- Rossini PM, Barker AT, Berardelli A, Caramia MD, Caruso G, Cracco RQ, et al. Non-invasive electrical and magnetic stimulation of the brain, spinal cord and roots: Basic principles and procedures for routine clinical application. report of an IFCN committee. *Electroencephalography and Clinical Neurophysiology*, 91:79-92, 1994.
- Ruohonen J, Karhu J. Navigated transcranial magnetic stimulation. *Clinical Neurophysiology*, 40: 7–17, 2010.
- Rösler, J, Niraula B, Strack V, Zdunzyck A, Schilt S, Savolainen P, Lioumis P, Mäkelä J, Vajkozy P, Frey D, Picht T. Language mapping in healthy volunteers and brain tumor patients with a novel navigated TMS system: Evidence of tumor-induced plasticity. *Clinical Neurophysiology*, 125: 526-536, 2014.
- Schmidt S, Bathe-Peters R, Fleischmann R, Rönnefarth M, Scholz M, Brandt SA. Nonphysiological factors in navigated TMS studies; confounding covariates and valid intracortical estimates. *Human Brain Mapping*, 36:40-49, 2015.
- Sollmann N, Picht T, Mäkelä JP, Meyer B, Ringel Krieg SM. Navigated TMS refutes negative left sided fMRI activation for language in a patient with a left fronto-opercular GBM : Case Report. *Journal of Neurosurgery*, 118: 175-179, 2013a.
- Sollmann N, Hauck T, Hapfelmeier A, Meyer B, Ringel F, Krieg SM. Intra- and interobserver variability of language mapping by navigated transcranial magnetic brain stimulation. *BMC Neuroscience*, 14: 150, 2013b.
- Sollmann N, Ille S, Hauck T, Maurer S, Negwer C, Zimmer K, Ringel F, Meyer B, Krieg SM. The impact of preoperative language mapping by repetitive navigated transcranial magnetic stimulation on the clinical course of brain tumor patients. *BMC Cancer*, 15: 261, 2015a.
- Sollmann N, Ille S, Obermueller T, Negwer C, Ringel F, Meyer B, Krieg SM. The impact of repetitive navigated transcranial magnetic stimulation coil positioning and stimulation parameters on human language function. *European Journal of Medical Research* 20:47, 2015b.
- Sollmann N, Giglhuber K, Tussis L, Meyer B, Ringel F, Krieg SM nTMS-based DTI fiber tracking for language pathways correlates with language function and aphasia – A case report. *Clinical Neurology and Neurosurgery*, 136: 25–28, 2015c.
- Tarapore PE, Tate MC, Findlay AM, Honma SM, Mizuiri D, Berger MS, Nagarajan SS. Preoperative multimodal motor mapping: a comparison of magnetoencephalography imaging, navigated transcranial magnetic stimulation, and direct cortical stimulation. *Journal of Neurosurgery*, 117(2): 354-62, 2012.
- Tarapore PE, Findlay AM, Honma SM, Mizuiri D, Houde JF, Berger MS, Nagarajan SS. Language mapping with navigated repetitive TMS: Proof of technique and validation. *Neuroimage* 82: 260–272, 2013.
- Vitikainen A-M, Lioumis P, Paetau R, Salli E, Komssi S, Metsähonkala L, Paetau A, Kičić D, Blomstedt G, Valanne, L, Mäkelä JP, Gaily E: Combined use of non-invasive techniques for improved functional localization for a selected group of epilepsy surgery candidates. *NeuroImage* 45: 342-348, 2009.
- Vitikainen A-M, Salli E, Lioumis P, Mäkelä JP, Metsähonkala L. Applicability of nTMS in locating the motor cortical representation areas in patients with epilepsy. *Acta Neurochirurgica*, 155: 507-518, 2013.
- Vitikainen A-M, Mäkelä E, Lioumis P, Jousmäki V, Mäkelä JP. Accelerometer-based automatic voice onset detection in rTMS. *Journal of Neuroscience Methods*, 253: 70–77, 2015.